



## PATIENT

Zeus Hernandez

## PRESENTING CLINICAL SIGNS

History: Acute onset seizure, increased RR. Echo NSF (EL 4/3/23).

## SPECIES

Canine

## BREED

Husky

## SEX

Male Neutered

## AGE

1 year

## WEIGHT

59 lbs

## INTERPRETED BY

Maggie Machen Lamy,  
DVM, DACVIM  
(Cardiology)

## IMAGING PERFORMED BY

Time analyzed	23:45h
Mean heart rate	83bpm
Maximum heart rate	211bpm
Minimum heart rate	36bpm
VPCs	0
APCs	0

Interpretation: Underlying normal sinus rhythm with presumably appropriate rate variation (no diary provided). No dysrhythmias appreciated.

Rhythm diagnosis: Sinus rhythm.

## RECOMMENDATIONS

Normal tracing with no cause for seizure/RR elevation identified. Consider an event monitor if arrhythmias are persistently suspected, further work up (neurologic evaluation, referral, labs, etc) based upon clinical signs. Baseline CXR are strongly recommended with a neurology consult as the next step.

## IMAGES



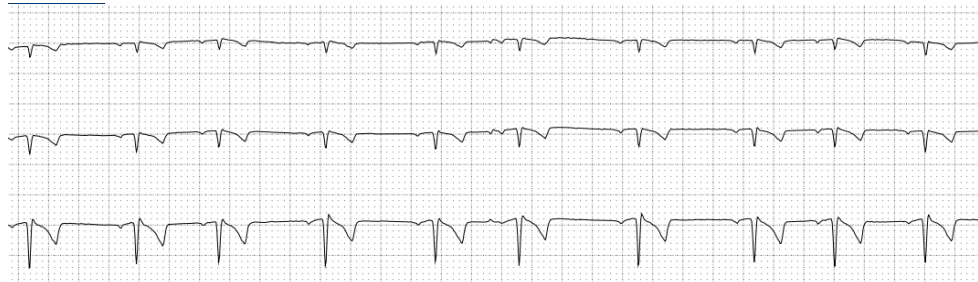

## HOSPITAL NAME

Rockaway AH

The information and recommendations provided are based on the images presented by the referring veterinarian. No evaluation can be communicated regarding pathology that was not visible in the image/video clips provided.

Thank you for this referral. If the clinical or image interpretation does not parallel your findings or if I can be of any further assistance please contact me.

## REFERRING VET

Dr. Maniar

Maggie Machen Lamy, DVM  
Diplomate of the American College of Veterinary Internal Medicine (Cardiology)  
info@sonopath.com

## INVOICE

30125

## DATE

4/7/23